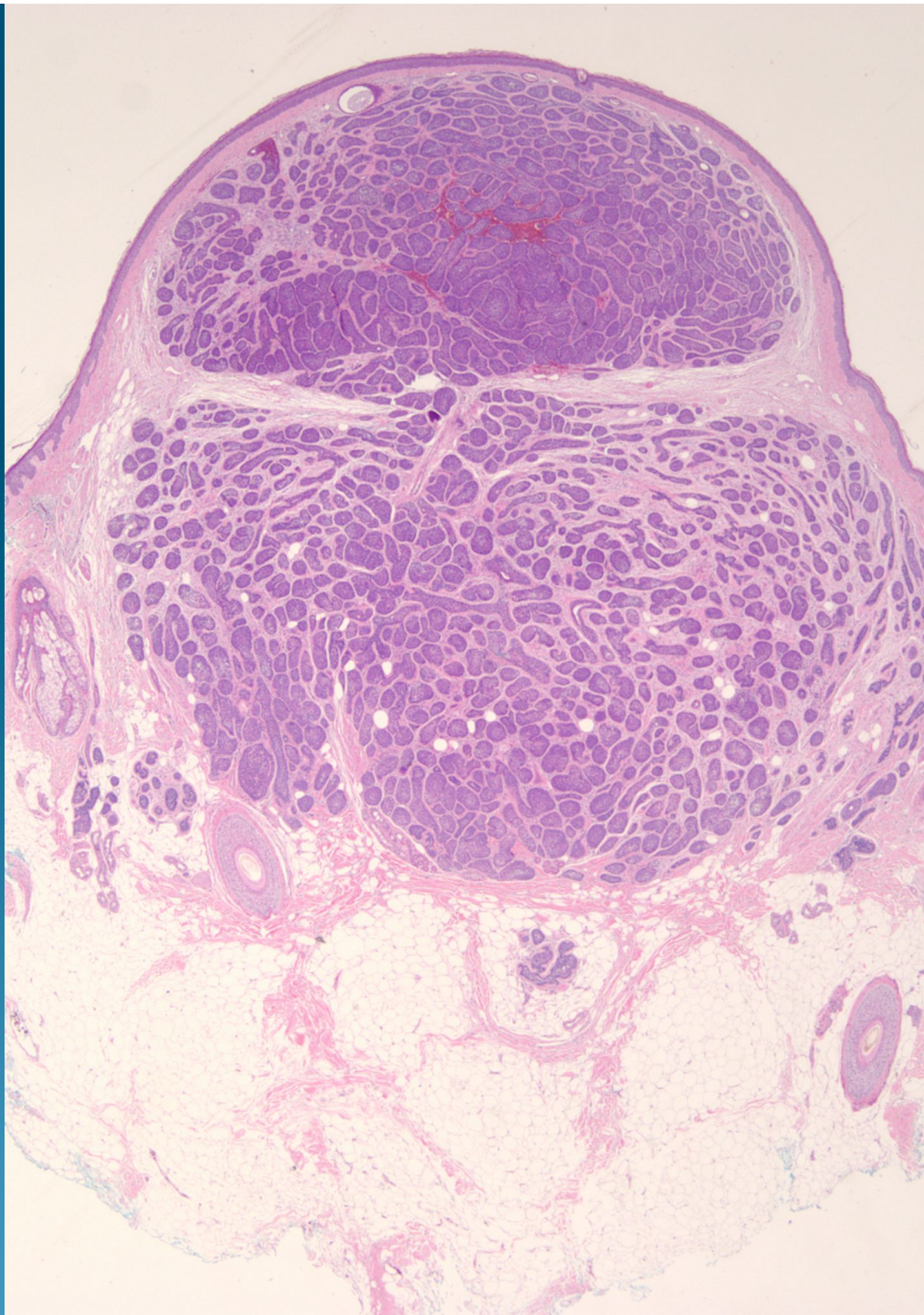
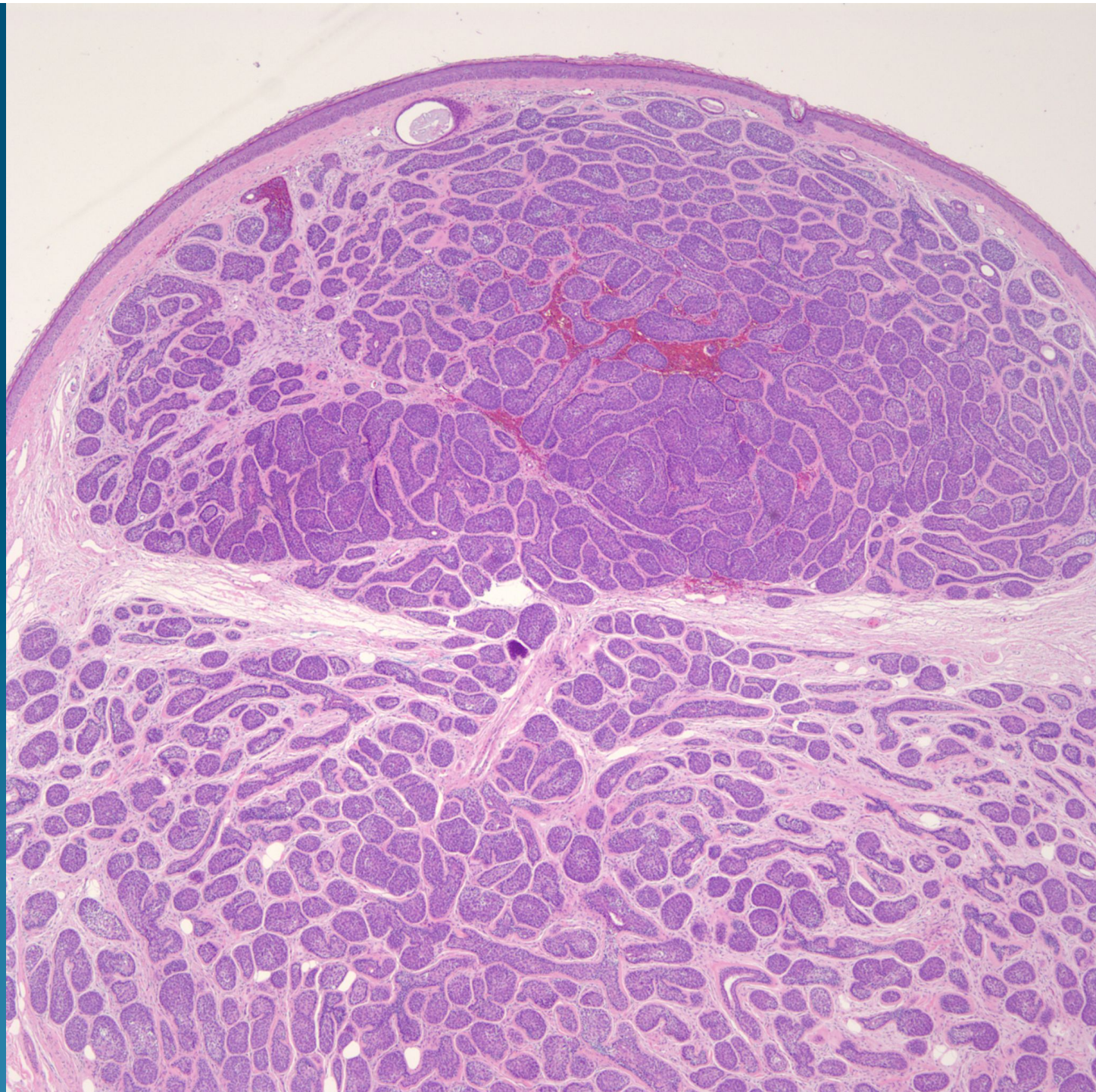
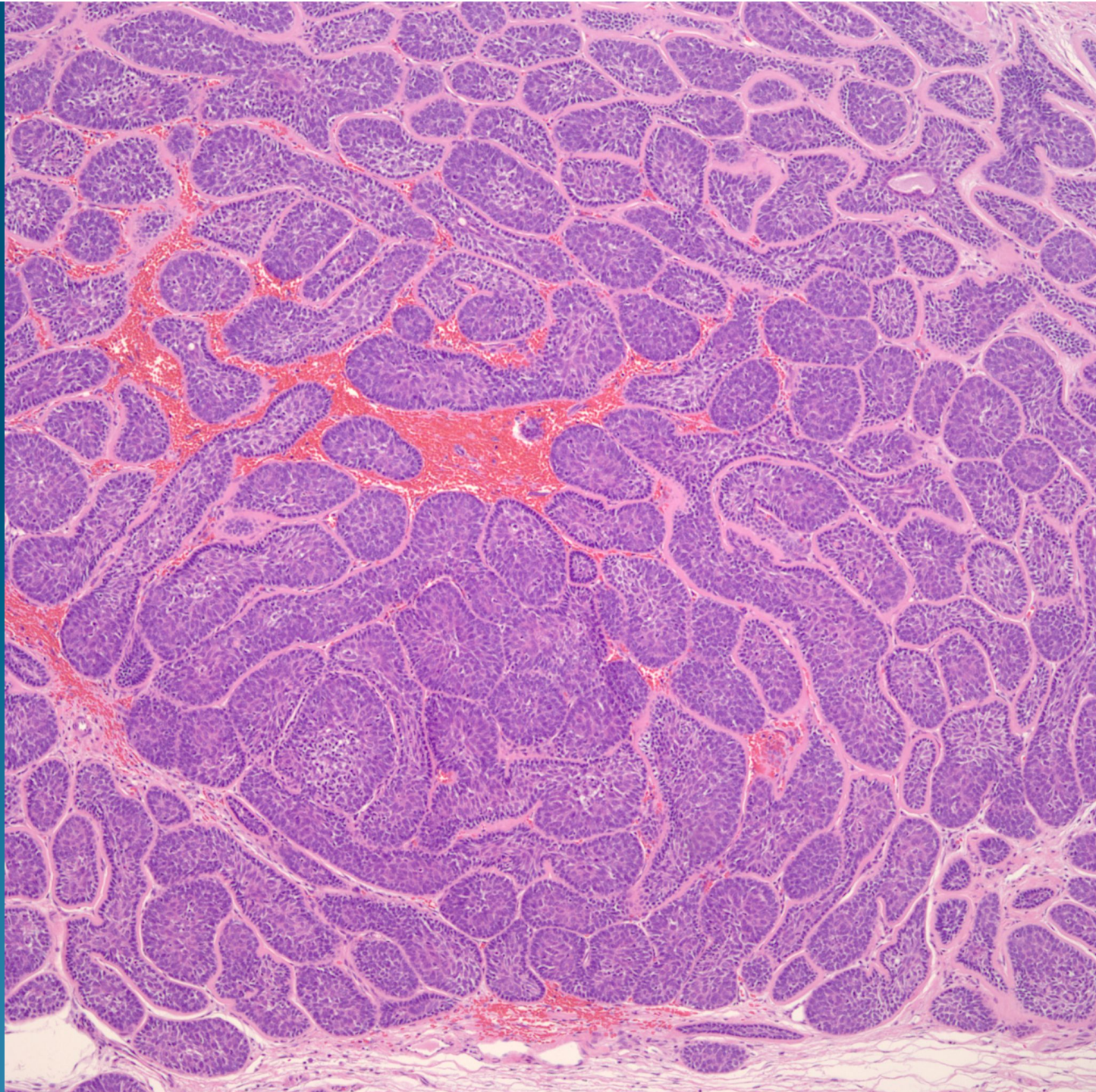
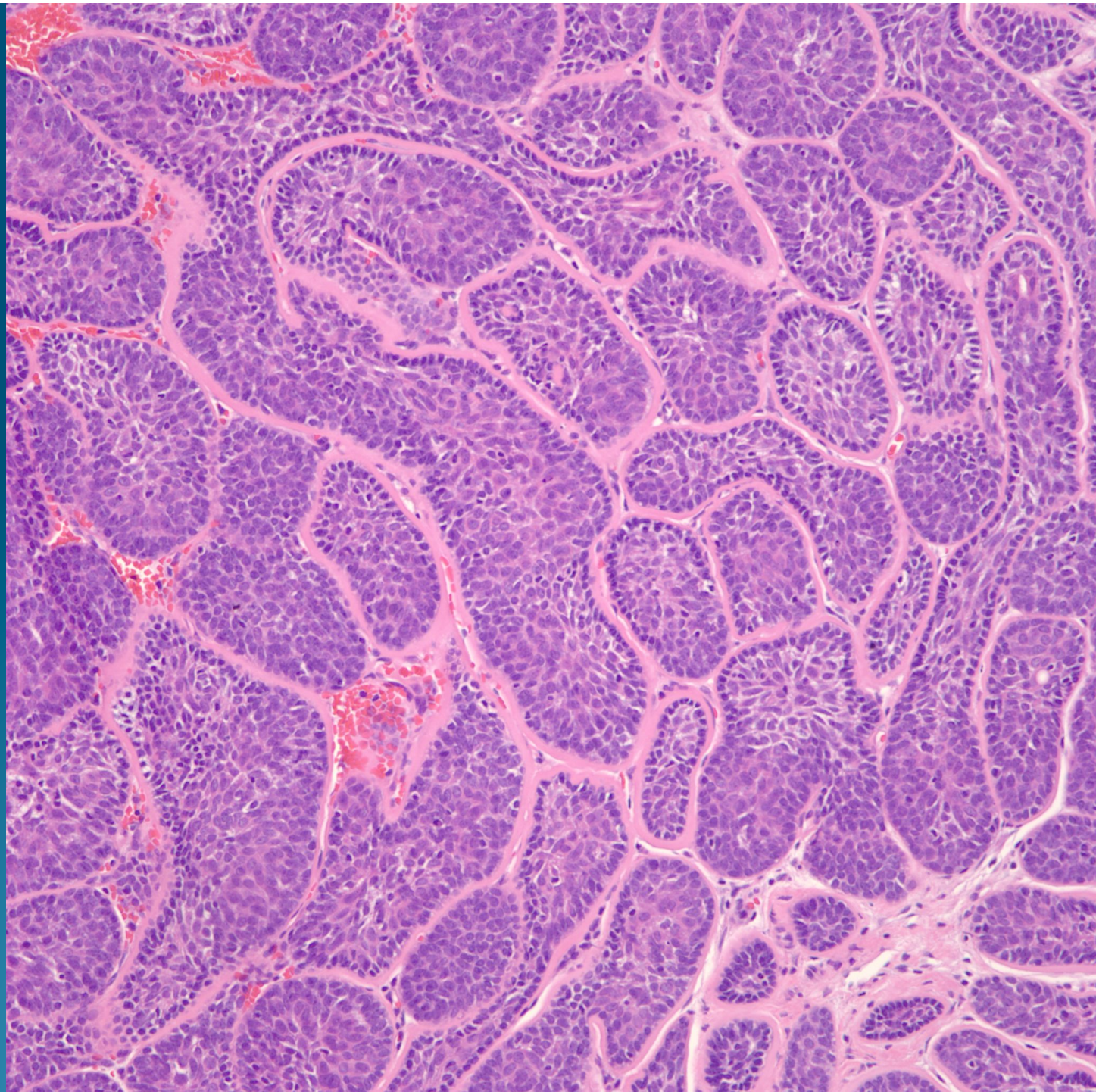
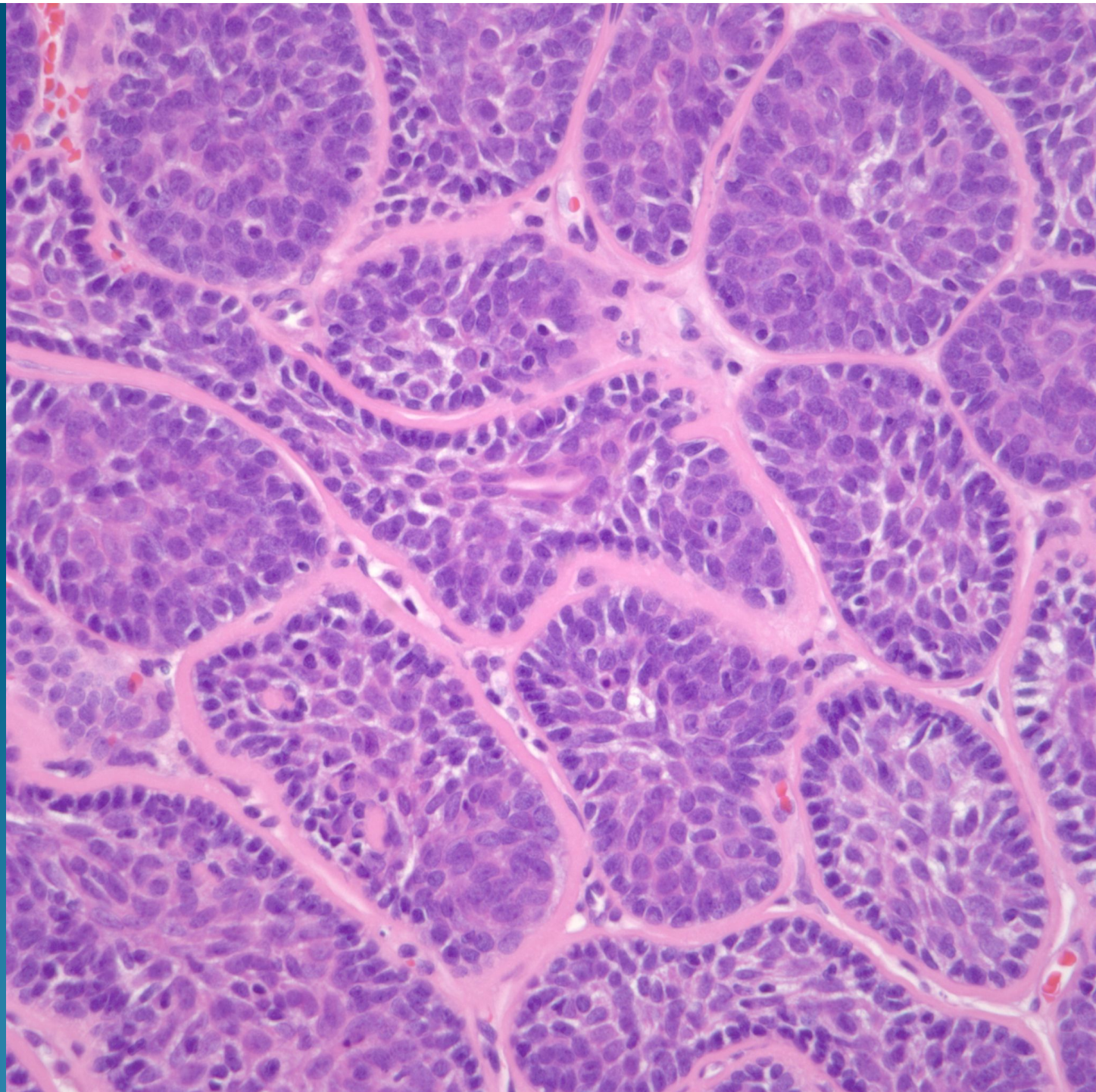












What is the best diagnosis?

- A. Cylindroma
- B. Nodular hidradenoma
- C. Trichoblastoma
- D. Nodular basal cell carcinoma
- E. Eccrine spiradenoma

Cylindroma

Dermal circumscribed tumor

Jigsaw
Puzzle
pattern



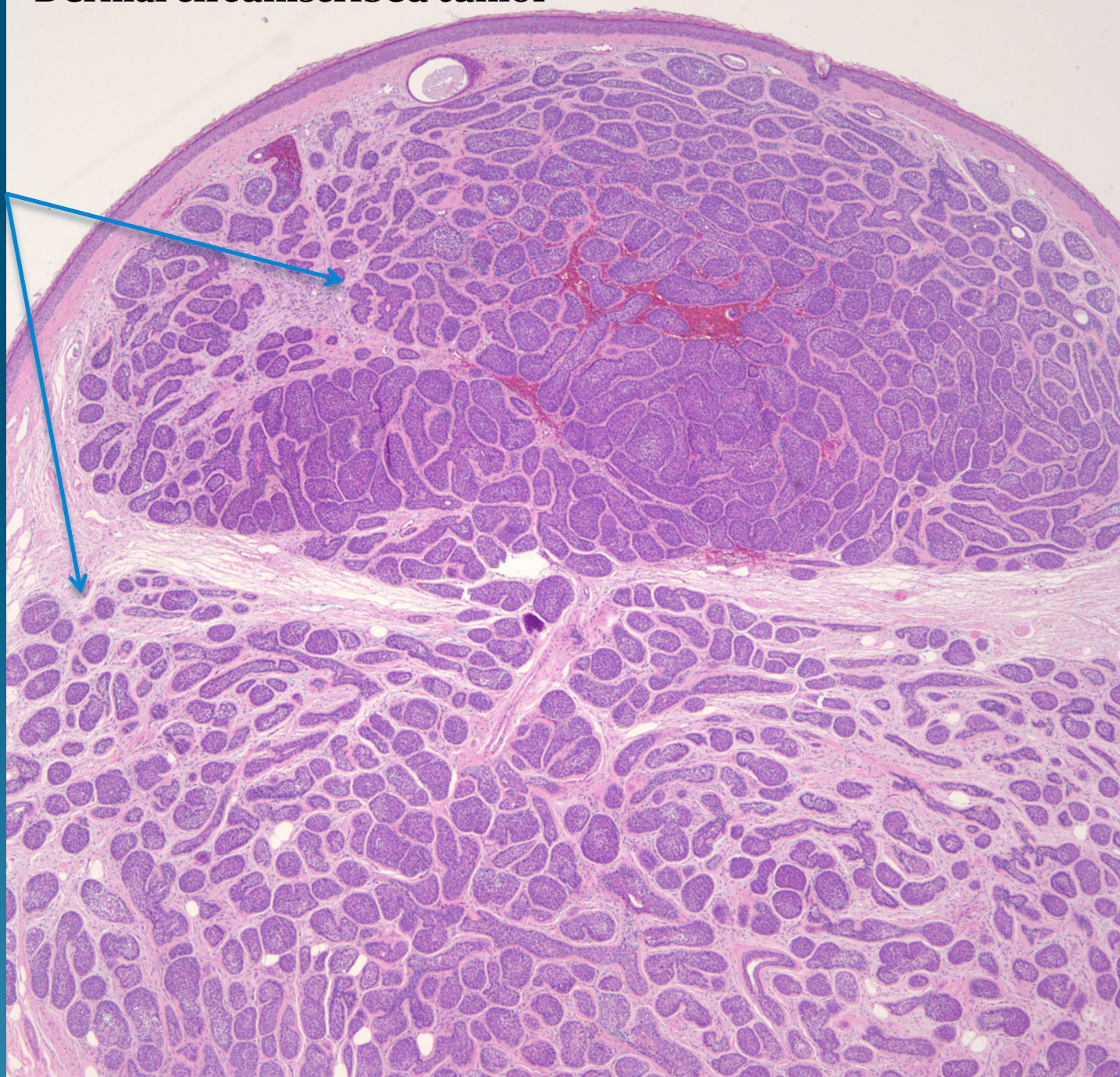

Cytologi-
cally
Bland
cells